Current Trends in Natural Sciences (on-line)

ISSN: 2284-953X ISSN-L: 2284-9521 Current Trends in Natural Sciences (CD-Rom) ISSN: 2284-9521 ISSN-L: 2284-9521

MODIFICATION OF HEMATOLOGICAL INDICATORS IN PARACETAMOL INTOXATION IN ALBINO NMRI MICE AND EVIDENCE OF PROTECTIVE EFFECT OF SILYBUM MARIANUM VEGETAL EXTRACT

Mădălina Elena Scarlat ¹*, Monica Bucă ¹, Magdalena Cristina Zagardan ¹, Alexandru Gabriel Marinescu ¹, Cristina Maria Ponepal ¹, Monica Popescu ¹, Alina Păunescu ¹

¹University of Pitesti, Faculty of Sciences, Târgu din Vale St. 1, 110040, Pitești Romania

Abstract

The medicine is either a substance or a combination of several substances used to diagnose, prevent, improve or cure a disease. The use of drugs provides many benefits, but it also involves risks because, following drug-body interaction, adverse effects or reactions occur. These undesirable reactions are favored by polymedication, long-term treatment and particular physiological states (pregnancy, breastfeeding, elderly) or pathological conditions (kidney failure). In daily practice, Paracetamol is a commonly used medicine, covering almost all specialties and age groups. It is part of non-opioid analgesics and antipyretics, often used to treat pains with different localizations and intensities. The purpose of this paper is to investigate the effects of experimental intoxication with Paracetamol, highlighting the beneficial effect of the Silybum marianum vegetal extract on the haematological index in NMRI Albino mice. We used paracetamol in the form of injection, known as perfgalgan (Bristol-Myers Squibb), at the dose of 400 mg/kg/body of substance, and the plant extract from Silibum marianum was given by oral gavage after Paracetamol intoxication. In order to accomplish the purpose of this paper, the number of hematiocytes, leucocytes and the amount of hemoglobin was determined in the four experimental variants: the control group, the group in which the mice were experimentally intoxicated with Paracetamol, the group in which, after the experimental intoxication with Paracetamol, the mice were treated with vegetable extracts of Silibum marianum, and the group in which the mice were treated only with Silibum marianum vegetal extract.

Keywords: Experiment, mice, paracetamol, Silybum marianum.

1. INTRODUCTION

Paracetamol is an analgesic and antipyretic medicine widely used in medicine, being used and sold with or without prescription in many countries (Kittisupamangkol, 2009).

Acute poisoning with Paracetamol has 4 stages:

- The initial stage (0-24 hours) is characterized by nausea, vomiting, anorexia, lethargy, sweating;
- Intermediate stage (24-48 hour, characterized by increased transaminases (AST, ALT), bilirubin:
- Hepatic stage (3-4 days), concretized by hepatic encephalopathy, confusion, lethargy, vomiting, spontaneous bleeding, coma;

Current Trends in Natural Sciences

Vol. 7, Issue 14, pp. 230-235, 2018

Current Trends in Natural Sciences (on-line) ISSN: 2284-953X ISSN-L: 2284-9521 Current Trends in Natural Sciences (CD-Rom) ISSN: 2284-9521 ISSN-L: 2284-9521

- The recovery period, which lasts for up to five days, during which the transaminase values return to normal, and the liver structure recovers within 3 months of intoxication.

Paracetamol induced poisoning model is commonly used to study potential hepatoprotective activity of various plant extracts.

Silybum marianum (SM), known as the armor, is a plant that grows in the form of bushes, reaching the length of 2m, preferring less sandy soils, especially stony ones. The plant has been used to treat various diseases more than 2000 years ago, a plant of Mediterranean origin, being widespread throughout Europe and Central Asia, including Romania.

For therapeutic purposes, crushed seeds are used, which are rich in saponosides, silimarin, fitomelan, fumaric acid, all of which favor the regeneration of liver cells and enhance the liver's property to protect itself from infection.

It has been demonstrated by numerous studies and experiments that silimarin has hepatoprotective properties and is often used to treat different liver disease (Elmowafy M. et al., 2013), especially caused by oxidative stress (Féfer J. and Lengyel G., 2012).

Rasool et al. monitored the ability of silimarine and glycyrrhizin to reduce oxidative stress in mice with hepatic lesions caused by carbon tetrachloride (CCl4). Thus, male Wistar mice were divided into 6 groups as follows: the first group- witness, while groups 2, 3, 4, 5 and 6 received a single dose of CCl4 (50% solution of CCl4 in liquid paraffin, administering peritoneal 2ml / kg) twice a week to induce hepatic injury. For 6 weeks the animals were fed with silimarine and glycyrrhizin in different doses. It has been found that CCl4 determines hepatic injury by significantly elevating alanine aminotransferase (ALT), aspartate aminotransferase (AST), alkaline phosphatase (ALP) and reactive thiobarbituric acid (TBARS), at the same time as total protein and glutathione reduction activities (GSH), superoxide dismutase (SOD) and catalase (CAT).

Treatment with different doses of silimarine and glycyrrhizin significantly reduced ALT, AST, ALP and TBARS levels, and increased GSH, SOD and CAT levels.

Midia Kamali and Arman Seyed Mostafaei also highlight the hepatoprotective effects of feed mixtures containing *Silybum marianum* in experimental conditions induced by carbon tetrachloride (CCl4) in broiler chickens. In the experiment the chickens were divided into 6 groups: the first group – for control, where the chickens were fed with supplements, the birds in the second group were fed basal diets and received CCl4, the birds in the third group were fed with the diet basal supplemented with 60ppm extract of *Silybum marianum* fruit, birds in groups 4-6 had basal diet supplemented with 40ppm SM and CCl4, 60 ppm S.M. and CCl4, and 80 ppm and CCl4. Blood samples were taken to determine alanine aminotransferase (ALT), aspartate aminotransferase (AST), glutamine oxaloacetic transaminase (SGOT), serum pyruvate glutamate transaminase (SGPT), total protein, albumin, globulin and hepatic cytochrome P450.

In the groups of mice treated with CCl4, the medium values of ALT, AST, SGOT and SGPT serum increased significantly compared to the control group. CCl4 determined the elevation of cytochrome P450 while the administration of various concentrations of *Silybum marianum* determined its reduction. It has been observed that treatment with *Silybum marianum* fruit extract has considerably reduced tissue damage caused by CCL4.

Also in their paper, Abdo M. et al. evaluated the effect of oral administration of silimarine extract. A dose of silimarine extract (20 or 100 mg / kg body weight) was administered via oral gavage. Subsequently, the mice were injected with a single dose of CCI4 (2 ml / kg body weight).

After 24 hours, the ratio between liver weight and body weight, serum transaminase levels and histological analyzes showed significant liver damage that was inhibited by silymarin in a dose-dependent manner. Molecular analysis has shown that silimarin has reduced expression of pro-

Current Trends in Natural Sciences

Vol. 7, Issue 14, pp. 230-235, 2018

Current Trends in Natural Sciences (on-line) ISSN: 2284-953X ISSN-L: 2284-9521 Current Trends in Natural Sciences (CD-Rom) ISSN: 2284-9521 ISSN-L: 2284-9521

inflammatory MCP-1 chemokine, TGF-beta proinflammatory cytokine, and collagen I in isolated hepatic stellate cells (HSCs), these being the key effector cells of hepatic fibrosis.

As a general conclusion of this experiment, it can be argued that the oral administration of the tested silimarine extract inhibited the hepatocellular lesion, proving that silimarine extract had direct effects on the expression of pro-inflammatory and pro-fibrogenic genes in HSC in vitro.

2. MATERIALS AND METHODS

In the present study were used white Swiss albino mice - NMRI strain, weighing over 30 g, maintained under standard laboratory conditions, in metal cages with special feed and water ad libitum at circadian rhythm controlled 12 hours day / 12 hours of darkness, and an ambient temperature of 22 ± 2 °C.

Animals come from SPF Animaleria, Baneasa Station, Cantacuzino Institute - Bucharest.

Four groups were used in the experiment, each group consisting of 10 mice, such as: a witness group, a group of mice injected intraperitoneally with Paracetamol at a dose of 400mg / kg body, a group of mice injected 400mg / kg body Paracetamol and treated with gavage with 0.2ml armor extract for 14 days, given once every 7 days, and a group treated only with a 0.25ml armor extract administered by gavage once every 7 days for two weeks.

The weight of the animals was tracked by daily weighing, using electronic scales.

Vegetable extracts of armor were obtained by two primary and advanced processing, using ethanol as the solvent in various concentrations (Lupuleasa et al, 2005).

Determination of the number of blood and white blood cells was performed by hematocytometric technique, using the Thoma counting chamber (Picoş and Năstăsescu, 1988).

Determination of hemoglobin concentration was achieved using the cyanomethemoglobin method (Jain, 1986).

The experiments were conducted in compliance with the bioethics norms and the European directives on the protection of animals used for scientific purposes.

3. RESULTS AND DISCUSSIONS

As a result of the determination of the number of elements (liver and leucocytes), average values were shown in Figures 1 and 2.

Analyzing the results presented in Figure 1, there is a 19% decrease in the number of red blood cells at 7 days after the administration of Paracetamol at 400 mg / kg / body, compared to the witness group, with a slight increase in 14 days from the administration of the $Silybum\ marianum\ plant$ extract. Significant reduction (p <0.05) in the number of red blood cells indicates, in addition to damage to mature red blood cells, a decrease in the erythropoiesis process, indicating a possible inhibition of the release of erythropoietin from the kidneys.

Similar results have been obtained by Oyedeji K.O. and Collab (2013) but also Daniel and Clement (2008).

Following the evolution of leukocyte counts in Figure 2, a significant increase (p<0.05) was observed, with a 32% number of white blood cells versus the witness variant at 7 days after Paracetamol administration at a concentration of 400 mg / kg body weight, after which a slight decrease of the values is observed, which can indicate the beneficial effect of *Silybum marianum* plant extract after 7 days after its administration in the concentration of 0.25 ml.

Current Trends in Natural Sciences (on-line) ISSN: 2284-953X ISSN-L: 2284-9521 Current Trends in Natural Sciences (CD-Rom) ISSN: 2284-9521 ISSN-L: 2284-9521

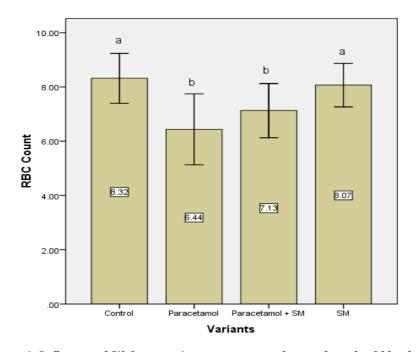

Figure 1. Influence of Silybum marianum extract on the number of red blood cells $(Nx106/\mu l)$ in case of paracetamol-induced toxicity $(Control = variant\ control;\ Paracetamol = paracetamol\ 400mg\ /\ kg\ body\ weight\ group;$ P+SM= paracetamol\ group\ 400mg\ /\ kg\ body\ treated\ with\ Silybum\ marianum\ extract\ SM= group\ treated\ with\ Siybum\ marinum\ vegetal\ extract;\ the\ letters\ represent\ the\ Duncan\ test\ interpretation:\ Different\ letters\ show\ significant\ differences,\ p<0.05)

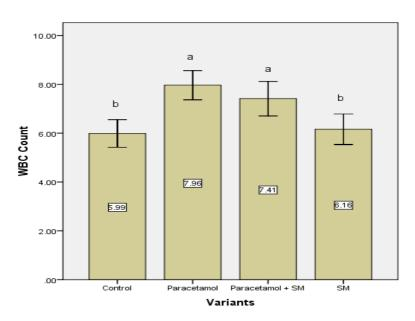

Figure 2. Influence of Silybum marianum extract on the number of Leukocytes $(Nx10 \,\square\,/\,\mu l)$ in case of paracetamol-induced toxicity. (Control = variant control; Paracetamol = group with paracetamol 400mg / kg body weight; P + SM = group with paracetamol 400mg / kg body treated with Silybum marianum extract, SM = group treated with Silybum marinum vegetal extract; the letters represent the Duncan test interpretation: different letters show significant differences, p < 0.05)

Current Trends in Natural Sciences (on-line) ISSN: 2284-953X ISSN-L: 2284-9521 Current Trends in Natural Sciences (CD-Rom) ISSN: 2284-9521 ISSN-L: 2284-9521

At 7 days after the administration of Paracetamol at a concentration of 400 mg / kg body weight, hemoglobin decreased (Figure 3), indicating a reduction in oxygen transport capacity and implicitly a reduction in tissue oxygenation.

This result is consistent with that obtained by Oyedeji K.O. et al. but also by Adedapo et al (2007).

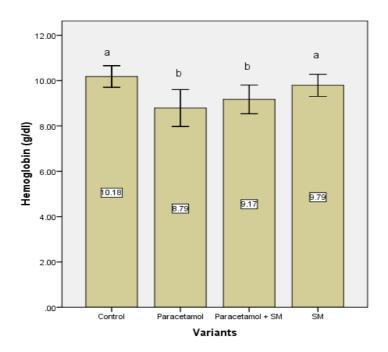

Figure 3. Influence of Silybum marianum extract on hemoglobin in the case of paracetamol-induced toxicity (Control = variant control; Paracetamol = group with Paracetamol 400 mg / kg body weight; P + SM = group with Paracetamol 400 mg / kg body treated with Silybum marianum extract, SM = group treated with Silybum marinum plant extract; (the letters represent the interpretation of the Duncan test: different letters show significant differences, p < 0.05)

4. CONCLUSIONS

The results obtained showed that there were significant changes in the number of red blood cells and leucocytes after administration of paracetamol at a concentration of 400~mg / kg / body as compared to the witness group, in the sense that it produced a decrease of 19% compared to the witness group of the number of red blood cells at 7 days after administration, with a 32% increase in white blood cell count.

Also, the decrease in hemoglobin was found 7 days after paracetamol administration, indicating a reduction in oxygen transport capacity and implicitly a reduction in tissue oxygenation, as well as a possible occurrence of anemia.

After the *Sylibum marianum* plant extracts, we notice a slight recovery of the number of red blood cells and leucocytes, which can demonstrate the beneficial effect of *Sylibum marianum* extracts. Paracetamol caused insignificant changes in the body weight of NMRI Albino mice after treatment

5. REFERENCES

with paracetamol.

Adedapo, A.A., Abratan, M.O., Olorunsogo, O.O. (2007) Effects of some plants of the spurge family on haematological and biochemical parameters in rats. *Veterinaski Arhiv*, 77(1), 29-38.

Current Trends in Natural Sciences

Vol. 7, Issue 14, pp. 230-235, 2018

Current Trends in Natural Sciences (on-line) ISSN: 2284-953X ISSN-L: 2284-9521 Current Trends in Natural Sciences (CD-Rom) ISSN: 2284-9521 ISSN-L: 2284-9521

- Daniel, E.I., Clement, O.N. (2008), Effect of ethanolic extract of Dennettia tripetala fruit on maematological parameters in albino Wista rats. *Nigeria Journal of Physiological Sciences*, 23(1-2), 13-17.
- Elmowafy, M., Viitala, T., Ibrahim, H.M. et al. (2013) Silymarin loaded liposomes for hepatic targeting: in vitro evaluation and HepG2 drug uptake., *European Journal of Pharmaceutical Sciences*, 50(2), 161–171.
- Féher, J., Lengyel, G. (2012). Silymarin in the prevention and treatment of liver diseases and primary liver cancer., U.S. *National Library of Medicine*, 13(1), 210-7.
- Freitag, A.F., Cardia, F.F.G., Ambrosio da Rocha, B., Aguitar, R.P., Maria de Souza Silva-Comar, F., Spironello, R.A., Grespan, R., Caparroz-Assef, S. M., Bersani, Amado, C.A., Cuman, R.K.N. (2015). Hepatoprotective effect of Silymarin (Silybum marianum) on Hepatotoxicity induced by Acetaminiphen in Spontaneously Hypertensive Rats, *Evid Based Complement Alternat Med.*, 538317.
- Gu, F., Gu, X., Xu, Q., Kang, W. (2014). Antioxidant activity in vitro and hepatoprotective effect of Phlomis maximowiczii in vivo. *African Journal of Traditional, Complementary, and Alternative Medicines*. 11(3), 46–52.
- Jain, N.C. (1986). Schalm's Veterinary Haematology 4th ed.Lea and Fabiger, Philadelphia.
- Kittisupamangkol, W. (2009). Liver injury from diclofenac of acetaminophen? Am J Gastroenterol, 104, 1862.
- Larson, A., (2007). Acetaminophen hepatotoxicity. Clin Liver Dis, 11, 525-48.
- Lupuleasa, D., Fica, C., Emese, S. (2005). Pharmaceutical Technology. Manual for students and pharmacy assistants, Ed. Carol Davila, Bucuresti, p.244-250.
- Mahli, A., Koch, A., Czech, B., Peterburs, P., Lechner, A., Haunschild, J., Müler, M., Hellerbrand, C. (2015). Hepatoprotective effect of silimarine extract orally administered to mice under carbon tetrachloride induced hepatotoxicity, *International Journal of Phytomedicine and Phytotherapy*, 1, 5.
- Midia, K., Arman, S.M. (2014). Hepatoprotective effect of Silybum marianum on experimental hepatotoxicity in broilers, *Comparative Clinical Pathology*, 23(4), 967-973.
- Nithianantham, K., Shyamala, M., Chen, Y., Latha, L.Y., Jothy, S.L., Sasidharan, S. (2011). Hepatoprotective potential of Clitoria ternatea leaf extract against paracetamol induced damage in mice, *Molecules*, 16(12), 10134-45.
- Oyedeji, K.O., Bolarinwa, A.F., Ojeniran, S.S. (2013). Effect of Paracetamol (Acetaminophen) on Haematological and reproductive parameters in male Albino rats. *Journal of Pharmacy and Biological Sciences*, 4, 65-70.
- Picoş, C.A., Năstăsescu Gh. (1988). Practical works on animal physiology, University of Bucharest Printing House, Faculty of Biology, Geography and Geology, Biochemestry Section, Bucharest.
- Rasool, M., Iqbal, J., Malik, A., Ramzan, H.S., Qureshi, M.S., Asif, M., Qazi, M.H., Kamal, M.A., Chaudhary, A.G., Al-Qahtani, M.H., Gan, S.H., Karim, S. (2014). Hepatoprotective Effects of Silybum marianum (Silymarin) and Glycyrrhiza glabra (Glycyrrhizin) in Combination: A Possible Synergy, *Evidence-Based Complementary and Alternative Medicine*.
- Shaker, E., Mahmoud, H., Mnaa, S. (2010). Silymarin, the antioxidant component and *Silybum marianum* extracts prevent liver damage, 48, 803-806.